

## CASE STUDY

- 95% WOUND REDUCTION
- TOTAL HEALING IN 8 WEEKS
- 1 ACTIGRAFT APPLICATION

### PATIENT:

67 year-old, female.

### WOUND HISTORY:

- ESRD
- DM2
- PVD
- Gangrene of the great toe
- Failed ray amputation an TMA
- Refused BKA

### PAST TREATMENTS:

Wound Vac & HBO



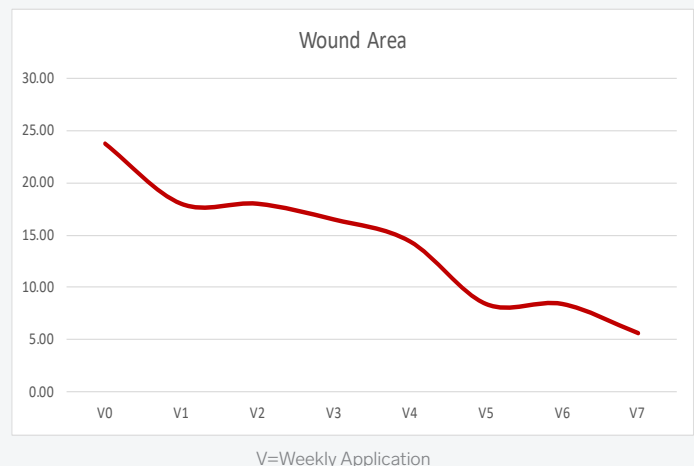

### OFFLOADING:

N/A

### ACTIGRAFT TREATMENT PROGRESSION:

